

Volume 12, Issue 4, April 2023



**Impact Factor: 8.423** 





6381 907 438





|e-ISSN: 2319-8753, p-ISSN: 2347-6710| www.ijirset.com | Impact Factor: 8.423| A Monthly Peer Reviewed & Referred Journal

|| Volume 12, Issue 4, April 2023 ||

| DOI:10.15680/IJIRSET.2023.1204036 |

# Review on Dental Cones in Treatment of Post Tooth Extraction Complications

Tanmay Yaligar<sup>1</sup>, Vineeta V Nagathan<sup>\*1</sup>, Apoorva V<sup>1</sup>

Department of Pharmaceutics, KLE College of Pharmacy, Hubballi, Karnataka, India<sup>1</sup>

**ABSTRACT:** At global level at least70% of the people sufferfrom dental problems. Some problems like sever periodontitis, tooth caries and injuries require tooth extraction. Post tooth extraction complications like bacterial infections, inflammation, pain, swelling, bleeding and so on. Dental cones are one of the innovative formulations for the post tooth extraction complications. Dental cones are more effective local therapeutic dosage form. Dental cones are used to reduce the bacterial infections, inflammatory response, bleeding, and pain. Currently the review article explains about problem of post tooth extraction complications, dimensions of cones, methods of preparation and its applications.

**KEY WORDS:** Dental cones, Post tooth extractions, Local drug delivery system.

#### I. INTRODUCTION

All over the world, dentists commonly perform dental extractions. Reports of the dental procedures that involve tooth extractions vary by nation and may be different across Western and non-Western nations. (1) The two most common causes that dentists and oral (and maxillofacial) surgeons perform dental extractions are caries and periodontitis. (2) Other common causes include trauma, periapical illness, orthodontics etc. (1) Some of the complications that occur due to tooth extraction are as follows

# $\textbf{Post-extraction complications.}^{(3)}$

- a) **Bleeding:** The most frequent postoperative haemorrhage that a dental surgeon encounter is bleeding from an extraction socket. <sup>(4)</sup>Bleeding could be a primary, reactionary, or secondary haemorrhage. <sup>(5)</sup>Depending on the clinician's experience, numerous local and systemic techniques have been used to reduce this bleeding. <sup>(6)</sup>
- b) **Swelling:**The inflammatory response to tooth extraction includes swelling or oedema after surgery. Poor surgical technique, especially harsh handling of the tissues, pulling on flaps to get access, and insufficient drainage all contribute to it. Additionally, each person's response to trauma varies greatly and does not appear to be tied to any of these criteria<sup>(7)</sup>
- c) **Dry socket:**Dry socket is a common post-extraction complication. It is characterised by postoperative discomfort at the site of the extraction that worsens between one and three days after the extraction and is accompanied by a completely or partially disintegrating blood clot in the alveolar socket that may or may not have halitosis. Approximately 1 percent to 5 percent of all extractions and up to 38 percent of mandibular third molar extractions result in dry socket lesions. (9)
- **d) Pain:** Post-extraction discomfort can be caused by an inadequate extraction, laceration of the soft tissues, exposed bone, infected sockets, or nerve injury. (7)
- e) **Trismus:**This is inability to open the mouth normally, trismus may result from oedema and swelling, in which case mouth opening gets better as the swelling subsides. Excessive downward pressure or holding the patient's mouth open wide for an extended amount of time might harm the temporomandibular joint, which can result in a more chronic, painful condition with symptoms of the pain dysfunction syndrome. (7)
- f) **Paraesthesia:** Paraesthesia is an altered sensation of numbness, partial loss of local sensitivity, burning, or tingling.<sup>(10)</sup>When alleviating incisions are overextended in the depth of the buccal sulcus, mental nerve is injured. <sup>(5)</sup>
- g) Post tooth extraction complications can be treated using systemic and local therapy, since usage of conventional therapy have shown several drawbacks including inadequate drug level at the periodontal pocket

<sup>\*</sup> Corresponding Author,



|e-ISSN: 2319-8753, p-ISSN: 2347-6710| www.ijirset.com | Impact Factor: 8.423| A Monthly Peer Reviewed & Referred Journal

# || Volume 12, Issue 4, April 2023 ||

# | DOI:10.15680/IJIRSET.2023.1204036 |

site, a quick drop in plasma antibiotic concentration to below therapeutic levels, the increasing prevalence of microbial resistance, and high peak plasma antibiotic concentrations that could be related to adverse effects. (11) In local drug delivery agents introduced by subgingival irrigation into periodontal pockets are antibiotic solutions, gels quickly washed away by the gingival fluid (12) and there are other local agents includes biodegradable films or membranes, platelet-rich fibrin (PRF), bone graft materials these having major drawbacks such as difficulties in handling, inconsistent action, and costly. (13,14)

So, to overcome the disadvantages of systemic and local drug delivery system and toprovide an effective therapy at the site of extraction, administration of dental cones is preferred. Dental cones are compressed or moulded tablets in the shape of a cone that are intended to be inserted into the empty socket following tooth extraction in order to stop bacterial growth and provide sustained release of an antibacterial medication or an astringent to stop bleeding.

The primary benefits of dental cone is to achieve the correct therapeutic dose and regulated drug release at the site, avoidance of an immunogenic response, and provision for the appropriate distribution of unstable GIT medicines or first-pass affected medications. (16)

# II. DIMENSIONS OF DENTAL CONE

The size of the cavity determines the size of the dental cones. Below figure (figure no: 1) shows the dimensions of PARASORB® Cone which are used in reduction of alveolar ridge atrophy after tooth extractions.(18) cones of these dimensions are used for molar tooth socket, based on the size of socket dimensions (table no: 1) are decided and designed.

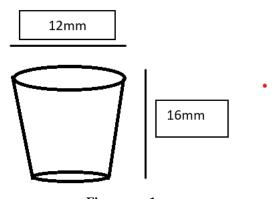

Figure no: 1

**Table no: 1**<sup>(19)</sup>

Tuble no. 1					
Molar	Crown width (M-D)	Root width at CEJ (M-D)	Root width at CEJ (B-L)	Root length	Trunk length
Max first	10.4 mm	7.9 mm	10.7 mm	13 mm	4.1 mm
Max second	9.8 mm	7.6 mm	10.7 mm	12.8 mm	4.2 mm
Mand first	11.4 mm	9.2 mm	9.0 mm	13.5 mm	3.27 mm
Mand second	10.8 mm	9.1 mm	8.8 mm	13.5 mm	3.28 mm

M-D = mesiodistal; B-L = buccolingual; max = maxillary; mand = mandibular.



|e-ISSN: 2319-8753, p-ISSN: 2347-6710| www.ijirset.com | Impact Factor: 8.423| A Monthly Peer Reviewed & Referred Journal |

# || Volume 12, Issue 4, April 2023 ||

# | DOI:10.15680/IJIRSET.2023.1204036 |

#### III. METHODS OF PREPRATION

- **a) Compression method:** Dental cones were made using ananti-bacterial compound or to reduce bleeding by containing an astringent or coagulant. The usual vehicle of these tablets is sodium bicarbonate, sodium chloride, or an amino acid <sup>(17)</sup>by compression method these cones were prepared. <sup>(16)</sup>
- b) By mould filling method:Dental cones were made using natural biodegradable polymers, in which weighed amounts of gelatin were dissolved in enough distilled water and left to hydrate for 30 minutes. After hydration, it was continuously stirred in a water bath set at 60°C until the gelatin was completely dissolved. Using the aforementioned remedy,co-polymer, sodium alginate, and PEG 400 were added with constant stirring as solubility enhancers and stabilisers. For proper mixing, the drug was separately dissolved in a small amount of ethanol and added to the polymeric solution. The solution was progressively poured into the mould after fully mixing for around 15 minutes. After that, the solution is given a five-minute period of uninterrupted standing. After that, the mould was left to set for 30 minutes in an ice bath. The prepared dental cones were kept in the refrigerator at 4°C until usage. (15)

# IV. CHARACTERIZATION OF DENTAL CONES(15)

#### Physical characterization

- a. Physical appearance and texture
- b. Surface pH
- c. Compressibility
- d. Tensile strength

#### Physiochemical characterization

- a. Swelling Index.
- b. Drug Content Estimation.
- c. In vitro Drug Release.
- d. Antibacterial Study.
- e. Stability study.

#### V. APPLICATIONS

- 1) Effective in reducing post extraction infection. (20)
- 2) Reducing the loss of alveolar ridge tissue following tooth extraction (socket preservation)
- 3) Local tamponade and hemostasis to control bleeding in different levels of contaminated wound cavities.
- 4) Post-oral surgery or oral and maxillofacial hematoma after tooth extraction. (18)
- 5) These cones can also useful in dry socket condition. (15)

#### VI. ADVANTAGES

- 1) The ability to achieve the correct drug level at the site of action.
- 2) The ability to locally modify tissue permeability.
- 3) Inhibition of protease activity.
- 4) Prevention of an immunogenic reaction, as well as provision for the appropriate distribution of first-pass metabolised medicines or unstable GIT medications. (16)
- 5) Quick and easy application.
- 6) Painless no further action is necessary
- 7) Secure and rapid hemostasis -No risk of secondary bleeding after tooth extraction
- 8) Superior tissue tolerability
- 9) Option for local antibiotic protection, reducing the need for systemic antibiotics
- 10) Excellent price/performance ratio. (18)



|e-ISSN: 2319-8753, p-ISSN: 2347-6710| www.ijirset.com | Impact Factor: 8.423| A Monthly Peer Reviewed & Referred Journal |

# | Volume 12, Issue 4, April 2023 |

# | DOI:10.15680/IJIRSET.2023.1204036 |

#### VII. LIMITATIONS

The main drawback of dental cones is that they are difficult for patients to apply, which results in low patient compliance.

- 1) Another drawback is that dental cones antibacterial components are ineffective against infections that live in nearby gingival connective tissues, which puts patients at danger of reinfection. (16,20)
- 2) The shape of the dental cones tablet must fit into the socket to remain in place.

#### VIII. MARKETED DENTAL CONES

- 1) ParasorbCone.
- 2) ParasorbConeGenta.
- 3) Parasorb HD Cone.
- 4) Parasorb Sombrero.

#### IX. CONCLUSION

These discussions have made delightfully evident that currently pharmaceutical industries introducing most of the innovative formulations in the market. The dental cones are administered locally for the treatment of post tooth extraction complications. Dental cones are effective therapeutic dosage form. They provide continues or regulated drug release, posttooth extraction in order to avoid bacterial growth and provide prolonged release of an antibiotic or an astringent to cease bleeding. We believe there is opportunity for further development in the usage of dental cones and pharmaceutical research.

#### REFERENCES

- 1. Broers DLM, Dubois L, de Lange J, Su N, de Jongh A. Reasons for Tooth Removal in Adults: A Systematic Review. Int Dent J. 2022 Feb 1;72(1):52–7.
- 2. Lee CY, Chang YY, Shieh TY, Chang CS. Reasons for permanent tooth extractions in Taiwan. Asia Pac J Public Health. 2015 Mar 4;27(2):NP2350–7.
- 3. Saravanan K. Assessment of post extraction complications in Indians. Bioinformation. 2021 Dec 31;17(12):1120–5.
- 4. H.C. Killey, G.R. Seward, L.W. Kay. An Outline of Oral Surgery Part II-Butterworth-Heinemann. Vol. 2, bristol: john wright & sons ltd. 1971.
- 5. Goswami A, Ghorui T, Bandyopadhyay R, Sarkar A, Ray A. A General Overview of Post Extraction Complications-Prevention, Management and Importance of Post Extraction Advices. Fortune Journal of Health Sciences. 2020;03(03).
- 6. Kumbargere Nagraj S, Prashanti E, Aggarwal H, Lingappa A, Muthu MS, Kiran Kumar Krishanappa S, et al. Interventions for treating post-extraction bleeding. Vol. 2018, Cochrane Database of Systematic Reviews. John Wiley and Sons Ltd; 2018.
- 7. Moore UJ. Principles of Oral and Maxillofacial Surgery Fifth edition. Vol. 5. 2001.
- 8. Latief S, Parmar R, Bhandari N, Singh G, Marish P. Original Research dry socket prevalence following third molar extraction [Internet]. International Journal of Research in Health and Allied Sciences |Vol. 2021.
- 9. Mamoun J. Dry socket etiology, diagnosis, and clinical treatment techniques. Vol. 44, Journal of the Korean Association of Oral and Maxillofacial Surgeons; 2018. p. 52–8.
- 10. Doh RM, Shin S, You TM. Delayed paresthesia of inferior alveolar nerve after dental surgery: case report and related pathophysiology. J Dent Anesth Pain Med. 2018;18(3):177.
- 11. Jain N, Jain GK, Javed S, Iqbal Z, Talegaonkar S, Ahmad FJ, et al. Recent approaches for the treatment of periodontitis. Vol. 13, Drug Discovery Today. 2008. p. 932–43.
- 12. M. GJ. Pharmacokinetic principles controlling efficacy of oral therapy. J Dent Res [Internet]. 1989 [cited 2022 Dec 31];68:1625–32.
- 13. Sasaki JI, Abe GL, Li A, Thongthai P, Tsuboi R, Kohno T, et al. Barrier membranes for tissue regeneration in dentistry. 2021 Jan 1 [cited 2023 Mar 28];8(1):54–63.



|e-ISSN: 2319-8753, p-ISSN: 2347-6710| www.ijirset.com | Impact Factor: 8.423| A Monthly Peer Reviewed & Referred Journal |

# || Volume 12, Issue 4, April 2023 ||

# | DOI:10.15680/IJIRSET.2023.1204036 |

- 14. Ahmed N, Gopalakrishna V, Shetty A, Nagraj V, Imran M, Kumar P. Efficacy of PRF vs PRF + biodegradable collagen plug in post-extraction preservation of socket. Journal of Contemporary Dental Practice. 2019 Nov 1 [cited 2023 Mar 28];20(11):1323–8.
- 15. Hiwe KA, Vikrant D, Wankhade P. Formulation and evaluation of dental cones for the treatment of periodontitis. 2022. Available from: www.ijcrt.org
- 16. Advankar A, Maheshwari R, Tambe V, Todke P, Raval N, Kapoor D, et al. Specialized tablets: Ancient history to modern developments. In: Drug Delivery Systems. Elsevier; 2019. p. 615–64.
- 17. L Lachman, HA Liberman, JL Kenig Bombay. Theory and practice of industrial pharmacy. 1987.
- 18. Parasorb® cone, parasorb® Cone Genta (with antibiotic protection).
- 19. Smith RB, Tarnow DP. Classification of Molar Extraction Sites for Immediate Dental Implant Placement: Technical Note. Int J Oral Maxillofac Implants. 2013;28(3):911–6.
- 20. RayiwndMourfield T, Mallett Barron J. Exodontia clinical evaluation of erythromycin dental cones in oral surgery. 1958 Jun;11(6):584-6





**Impact Factor: 8.423** 







# INTERNATIONAL JOURNAL OF INNOVATIVE RESEARCH

IN SCIENCE | ENGINEERING | TECHNOLOGY







📵 9940 572 462 🔯 6381 907 438 🔀 ijirset@gmail.com

